Journal of

Dental Research, Dental Clinics, Dental Prospects

Original Article

Detection of Helicobacter pylori in Oral Lesions

Soussan Irani¹* • Alireza Monsef Esfahani² • Farahnaz Bidari Zerehpoush³

Received: 1 January 2013; Accepted: 22 July 2013

J Dent Res Dent Clin Dent Prospect 2013;7(4):230-237 | doi: 10.5681/joddd.2013.037

This article is available from: http://dentistry.tbzmed.ac.ir/joddd

© 2013 The Authors; Tabriz University of Medical Sciences

This is an Open Access article distributed under the terms of the Creative Commons Attribution License (http://creativecommons.org/licenses/by/3.0), which permits unrestricted use, distribution, and reproduction in any medium, provided the original work is properly cited.

Abstract

Background and aims. Helicobacter pylori is a microaerophilic gram-negative spiral organism. It is recognized as the etiologic factor for peptic ulcers, gastric adenocarcinoma and gastric lymphoma. Recently, it has been isolated from dental plaque and the dorsum of the tongue. This study was designed to assess the association between *H. pylori* and oral lesions such as ulcerative/inflammatory lesions, squamous cell carcinoma (SCC) and primary lymphoma.

Materials and methods. A total of 228 biopsies diagnosed as oral ulcerative/inflammatory lesions, oral squamous cell carcinoma (OSCC) and oral primary lymphoma were selected from the archives of the Pathology Department. Thirty-two samples that were diagnosed as being without any pathological changes were selected as the control group. All the paraffin blocks were cut for hematoxylin and eosin staining to confirm the diagnoses and then the samples were prepared for immunohistochemistry staining. Data were collected and analyzed.

Results. Chi-squared test showed significant differences between the frequency of *H. pylori* positivity in normal tissue and the lesions were examined (P=0.000). In addition, there was a statistically significant difference between the lesions examined (P=0.042). Chi-squared test showed significant differences between *H. pylori* positivity and different tissue types except inside the muscle layer as follows: in epithelium and in lamina propria (P=0.000), inside the blood vessels (P=0.003), inside the salivary gland duct (P=0.036), and muscle layer (P=0.122).

Conclusion. There might be a relation between the presence of *H. pylori* and oral lesions. Therefore, early detection and eradication of *H. pylori* in high-risk patients are suggested.

Key words: Helicobacter pylori, oral ulcer, oral squamous cell carcinoma, oral lymphoma.

Introduction

The majority of head and neck cancer cases are related to tobacco use and heavy alcohol consumption. Other possible risk factors include viral infections, infection with *Candida* species and poor

oral hygiene.³ A number of bacterial species are associated with different cancers.⁴ Increasing evidence shows the association of bacteria with some oral cancers.^{5,6} There is also a great diversity between different biological surfaces in the oral cavity for colonization of different bacterial species. For exam-

¹Assistant Professor, Department of Oral & Maxillofacial Pathologisty, Dental Faculty, Hamadan University of Medical Sciences, Hamadan, Iran.

Associate Professor, Anatomical Pathologist, Department of Pathology, Medical School, Hamadan University of Medical Sciences, Hamadan, Iran

³Assistant Professor, Anatomical Pathologist, Department of Pathology, Medical School, Shahid Beheshti University of Medical Sciences, HakimLoghman Hospital, Tehran, Iran.

^{*}Corresponding Author; E-mail: sousanirani@gmail.com

ple, the salivary microbiota is mostly similar to that of the dorsal and lateral surfaces of the tongue but supragingival bacteria colonization is different from the microbiota on the oral soft tissue surfaces and in saliva.⁷

Helicobacter pylori (H. pylori) is a microaerophilic gram-negative spiral organism. In 1983, H. pylori was isolated for the first time by Marshall and Warren from human gastric biopsy specimens. ⁸ Different studies have revealed that H. pylori can be isolated from the oral cavity, dental plaque (supragingival and subgingival plaque), dorsum of the tongue and salivary secretions. 9-12 There are conflicting reports about the presence of *H. pylori* in the oral cavity and dental plague. Wide variations in the prevalence of H. pylori in the oral cavity are partly due to employing different detection methods. For example, in a study by Butt et al, using urease test and cytology, H. pylori was detected in 100% and 88% of dental plaque samples, respectively. 13 In another study, H. pylori was detected in the saliva of 54.1% and in dental pockets in 48.3% of examined cases, 11 and was considered a resident of the oral cavity. However. Chitsazi et al detected H. pylori in 34.1% of dental plaque samples.¹⁴

In addition, the presence of *H. pylori* was reported by Silva et al, using PCR, in 11.3% of supragingival plaque samples with or without periodontal diseases. In a study, Mravak-Stipetić et al detected *H. pylori* in 13.04% of patients with different oral lesions. In another study on head and neck malignant and premalignant conditions, *H. pylori* was detected in 62.2% of cases. *H. pylori* exists in high prevalence in the saliva and may be transmitted orally or via the fecal-oral route.

The association of *H. pylori* with the pathogenesis of peptic and duodenal ulcers, gastric adenocarcinoma and low-grade B-cell mucosa-associated lymphoid tissue lymphoma has also been proven. ^{19,20}

H. pylori might have a role in the pathogenesis of oral lesions, e.g. ulcers, carcinomas and lymphomas. To assess this association, this study was designed to detect *H. pylori* in oral lesions including ulcerative/inflammatory lesions, squamous cell carcinoma (SCC) and primary lymphoma.

Materials and Methods

A total of 228 biopsies diagnosed as ulcerative/inflammatory lesions, oral squamous cell carcinoma (OSCC) and oral primary lymphoma were selected from the archives of the Pathology Department. Thirty-two tissue samples taken from different areas of the oral cavity for other purposes, such as crown lengthening, and also samples with pathology reports stating "without significant pathological changes" were selected as the control group.

All the paraffin blocks were cut for H&E staining to confirm the diagnoses and then the samples were prepared for the immunohistochemistry (IHC) staining.

Briefly, 4-µm-thick sections of paraffin-embedded formalin-fixed specimens were cut. The slides were deparaffinized, rehydrated and pre-treated with trypsin for 40 minutes at 37°C according to manufacturer's instructions (Novocastra, UK). The endogenous peroxidase activity was blocked, followed by incubation with lyophilized rabbit polyclonal antibody (Novocastra) at a dilution of 1:20 for 1 hour. DAB was used to visualize the complex. Then, the sections were counterstained with hematoxylin and mounted. *H. pylori*-positive and -negative human gastric samples were used as positive and negative controls, respectively.

Statistical analysis was performed with SPSS 11.0.1 using chi-squared test. Statistical significance between the groups was set at P<0.05.

Results

In this study, there were 141 males (54.2%) and 119 females (45.8%). In general, the ages of the patients ranged from 7 to 80 years, with a mean age of 43.18 years. Demographic data of the samples are shown in Table 1.

Table 2 shows the presence of *H. pylori* in different areas of the oral cavity. According to Table 2, *H. pylori* positivity was mostly found in the tonsils and tongue, with 43 (16.5%) and 42 (16.1%) cases, respectively. *H. pylori* negativity was mostly found in the tongue, with 17 (6.5%) cases, followed by the buccal mucosa and oropharynx, with nine (3.4%) cases each. According to Table 2, most of the tonsil

Table 1. Demographic characteristics of samples

Study group	No. of cases	Male	Female	Median age (years)	Range of age	
Normal tissue	32 (12.3%)	9	23	39.6	7-78	
Ulcerative/Inflammatory lesion	117 (45%)	75	42	38.9	7-80	
Squamous cell carcinoma	83 (31.9%)	39	44	50.9	31-75	
Lymphoma	28 (10.7%)	18	10	42.3	34-68	
Total	260	141	119	43.18	7-80	

Table 2. Summary of *H. pylori* detection (in numbers) in different regions

			Ulcerative/I	nflammatory				
	Normal tissue		lesion		SCC		Lymphoma	
H. pylori status	+	-	+	-	+	-	+	-
Buccal mucosa	1	4	3	2	6	2	6	1
Floor of mouth	1	3	1	1	4	2	0	0
Tongue	1	3	26	13	13	0	2	1
Tonsil	1	2	37	2	2	0	3	2
Retromolar area	1	2	0	0	8	1	1	1
Gingiva	2	2	5	4	12	2	0	0
Vestibule	1	1	8	3	0	0	1	1
Palate	1	1	2	4	8	2	1	1
Soft palate	2	1	0	0	14	4	3	4
Oropharynx	2	1	0	0	14	4	3	4
Total	12	20	85	32	69	14	17	11

and tongue *H. pylori* positivity was found in ulcerative/inflammatory lesions, with 37 cases (14.2%) and 26 cases (10%), respectively. On the other hand, most of the *H. pylori*-positive SCC samples were found in the soft palate and oropharynx, with 14 cases (5.3%) each. The buccal mucosa was the most common site for *H. pylori* positivity in lymphoma, with six cases (2.3%).

Table 3 shows that the highest frequency of *H. pylori* positivity was detected in ulcerative/inflammatory lesions in 85 (32.6%) cases, followed by OSCC in 69 (26.5%) cases. The highest frequency of *H. pylori* negativity was also seen in ulcerative/inflammatory lesions, with 32 cases (12.3%), followed by normal tissue, with 20 cases (7.6%).

A summary of the presence of *H. pylori* in different tissue types is shown in Table 4. In all the lesions, *H. pylori* was mostly detected in the epithelium, with 181 cases (69.6%), followed by the lamina propria, with 86 cases (33.4%). In 19 (7.3%)

Table 3. Frequency of *H. pylori* detection in different lesions

Type of Lesion	H. p Posi- tive	H. p Negative	P
Normal tissue	12	20	All samples
	4.6%	7.6%	(0.000)
Ulcerative/Inflammatory	85	32	All lesions
lesions	32.6%	12.3%	(0.042)
SCC	69	14	
	26.5%	5.3%	
Lymphoma	17	11	
	6.5%	4.2%	
Total	183	77	
	70.4%	29.6%	

cases, *H. pylori* was detected in blood vessels, in 11 cases (4.2%) in salivary gland ducts and in one case (0.3%) in the muscle layer of the tongue.

As shown in Table 4, *H. pylori* epithelial positivity was mostly detected in ulcerative/inflammatory lesions in 85 cases (22.3%), followed by SCC in 67 cases (25.7%). Invasion to the lamina propria was also mostly detected in ulcerative/inflammatory lesions in 35 cases (13.5%), followed by SCC in 32 cases (12.3%).

Chi-squared test showed significant differences between the frequency of *H. pylori* positivity in normal tissues and the lesions examined (P=0.000). In addition, there was a statistically significant difference between the lesions examined (P=0.042).

Chi-squared test showed significant differences between *H. pylori* positivity and different tissue types except for intramuscular layer as follows: in the epithelium and in lamina propria (P=0.000), inside the blood vessels (P=0.003), inside salivary gland ducts (P=0.036), and muscle layer (P=0.122).

Discussion

In this study, the presence of *H. pylori* in normal oral tissues and oral lesions, ulcerative/inflammatory lesions, SCC and primary lymphoma were reviewed using IHC.

There are several methods to detect *H. pylori*. One of these is the urease test. But, in the oral cavity, there are other bacteria producing urease, including *Streptococcus* spp, *Haemophilus* spp and *Actinomyces* spp; therefore, it is hard to suggest that high urease activity in the oral cavity is indicative of the pres-

Table 4. Summary of *H. pylori* detection in different tissue types

Type of tissue					
Type of lesion	Epithelium	Lamina propria	Blood vessel	Salivary gland duct	Muscle layer
Normal tissue					
Ulcerative/Inflammatory	12 (14.6%)	10 (3.8%)	2	0	0
Lesions	85 (32.7%)	35 (13.4%)	7	9	1
SCC	67 (25.6%)	32 (12.3%)	7	1	0
Lymphoma	17 (6.5%)	10 (3.8%)	3	1	0

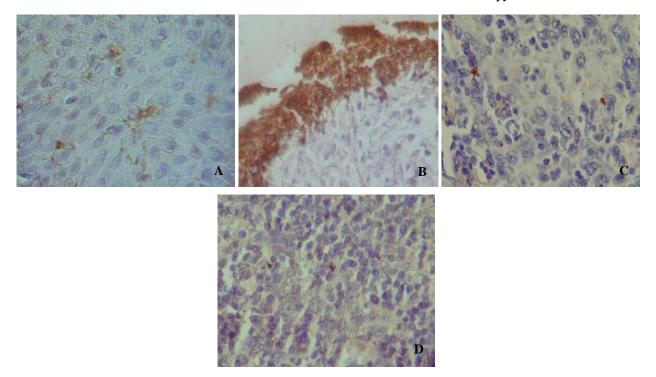

Figure 1. Sections of oral mucosa immunostained with H. pylori antibody. A) In the normal epithelium. B) Over the ulcer. C) In squamous cell carcinoma section. D) Primary lymphoma ($\times 1000$).

ence of *H. pylori*.²¹

In the stomach, culture technique has been considered "the gold standard." However, contrary to the stomach, there are many other organisms in the oral cavity. Therefore, there is a possibility of other faster-growing organisms in the culture media. On the other hand, in the oral cavity, the organisms in coccoid forms are nonculturable; therefore, the prevalence of *H. pylori* may be underestimated. Additionally, some previous studies have indicated that culture methods could very rarely isolate *H. pylori* from saliva. Some previous studies have shown that other microorganisms prevent *H. pylori* from growing in the culture media. 23,24

Polymerase chain reaction (PCR) is another accurate

method for detecting *H. pylori*; however, because different primers are used, the results are variable. In addition, due to false-positive results, partly due to the detection of cDNA from non-*H. pylori* organisms, the results are not reliable. ^{12,21,25} In case of a low number of organisms in the specimen, false-negative results may also occur. ²⁶ On the other hand, in the oral cavity, there is a complexity of microflora; hence, the specificity and sensitivity of selected primers are another important issue. ¹⁰ To increase the specificity of PCR and to avoid inhibitors, *H. pylori* should be separated from the contaminants. ²⁷ The other problem is that because *H. pylori* gene can be detected using PCR, it is not clear whether the gene found belongs to live bacteria or

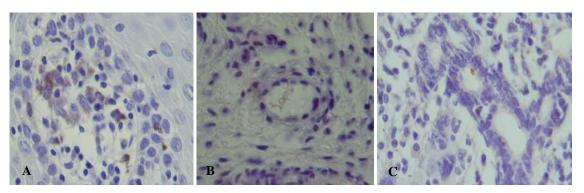

Figure 2. The coccoid and irregular forms of H. pylori. A) Within the lamina propria. Note also H. pylori in macrophages. B) Inside the blood vessel. C) Inside the salivary duct ($\times 1000$).

not.^{21,28} PCR detects the DNA of bacteria that are also not viable. PCR also detects small numbers of bacteria that may not have a significant impact on oral cavity infections.¹¹ PCR assays for *H. pylori* have a wide cross-reactivity and are positive when other microorganisms contain those sequences.²⁹ Finally, it is difficult to find sufficient patients with OSCC and oral primary lymphoma within a reasonable time frame.

IHC is another method for detecting *H. pylori*. Ito et al used reverse transcriptase PCR to detect *H. pylori* DNA in the histologic sections and compared the results with those obtained using IHC. They found that IHC is specific but less sensitive than PCR. ³⁰

In the present study, firstly, due to IHC specificity for *H. Pylori* detection and, secondly, due to the decision to show the location of *H. pylori* inside the tissue as well as its invasion to the lamina propria, IHC was employed to detect *H. pylori*.

H. pylori was detected in different regions of the oral cavity, in descending order, as follows: dental plaque, 82.3%, gargles, 51.1% and mucosa of the dorsum of the tongue, 37.5%, suggesting that *H. pylori* settles in more than one site.³¹ The number of microorganisms varies from one site to another within the oral cavity and is not uniformly distributed in the mouth.³²

Two mechanisms have been suggested for *H. pylori* pathogenesis. First, H. pylori interacts with surface epithelial cells, developing direct cell damage or producing pro-inflammatory mediators. 33-35 Second, H. pylori reaches the underlying mucosa to stimulate an immune response, leading to the release of different cytokines and oxygen radicals that transform the chronic gastritis into gastroduodenal ulcers and gastric carcinoma. 36-38 According to previous reports, H. pylori produces extracellular products that cause local and systemic immune responses, which can result in tissue damage. 39-41 Previous studies on the gastric mucosa indicated the presence of H. pylori in the lamina propria, the intercellular space as well as in the gastric lumen. 42 H. Pylori was also detected inside the blood vessels, which may explain H. pylori bacteremia, resulting in a systemic response.⁴³

Intercellular *H. pylori* was found in duodenal ulcer samples. ^{44,45} In areas like an ulcerated epithelium, *H. pylori* gets serum factors and therefore becomes more invasive. ⁴⁶

H. pylori can be found within the oral epithelium, such as buccal mucosa and the tongue. ^{17,47} In the present study, one case of a normal tonsil and 37 cases of ulcerated/inflammatory tonsils showed *H. pylori* positivity. In a study on 23 samples from tonsil and

adenoid tissues, *H. pylori* was detected in seven samples (30%, four tonsil tissues and three adenoid tissues). 48

In the current study, H. pylori was detected in 4.6% of normal samples and in 32.7% of ulcerative/inflammatory lesions. In a study on oral ulcers, H. pylori was detected in six (20.7%) out of 29 cases, and all the positive samples were located in the buccal mucosa.⁴⁷ In another study, Mravak-Stipetic et al, using PCR, detected H. pylori in four patients (12.5%) with recurrent aphthous ulcers. All the control samples were negative. 16 In another study on recurrent aphthous ulcers, 71.9% of cases were positive for H. pylori. 49 Fritscher et al, studying 105 children and adolescents, found that 9.4% of 53 patients with recurrent aphthous stomatitis were positive for H. Pylori, and in the control group only 3.8% were positive. They did not find any statistically significant relationship between the presence of H. Pylori and recurrent aphthous stomatitis. 50

In our series, 26.5% of SCCs and 6.5% of lymphomas showed H. pylori positivity. Rubin et al, working on 61 samples from head and neck malignant and premalignant conditions, detected H. pylori positivity in 16.3% of oral cavity samples. 17 In a study using swab samples of the oral mucosa and cancer lesion surfaces, no positive PCR results were obtained.²⁴ According to previous reports, oral cancer has a high risk of secondary primary tumors. Patients surviving a previous oral cancer have up to a 20-fold increased risk of developing a second primary oral cancer. 51,52 Poor oral hygiene increases the risk of oral cancer.⁵³ A recent study reported that 40% of 39 patients had viable H. pylori in their oral cavities despite H. pylori eradication. In addition, 56% of those without detectable H. pylori in the mouth before treatment had H. pylori in the oral cavity when re-examined after H. pylori eradication. 54 Presence of H. pylori in the oral cavity, even after treatment, might explain the development of secondary primary tumors. It has been shown that H. pylori can multiply not only in macrophages but also in dendritic cells and epithelial cells. Residency inside infected cells increases its resistance to antimicrobial treatment and protects it from humoral antibody attack. 16 These findings can explain treatment failure.

The presence of *H. pylori* in the stromal cell of the lamina propria, far from the epithelial basement membrane, indicates invasion.⁵⁵ Several studies have shown *H. pylori* invasion into the lamina propria of gastric mucosa, which can be an important factor in the induction and development of gastric inflammation.^{30,33,35,46} In the present investigation, *H. pylori*

was found in the epithelial layer of normal tissues as well as lesions in 69.6% and in the lamina propria in 33.4%, which can be clear evidence for the invasion of the bacteria. In one case, bacteria were found in the deep muscle layers of the tongue. Petersen et al found that *H. pylori* is able to pass through the endothelial layer. In the current study, in 7.3% of cases *H. pylori* was seen in the vessels, and it was also found in the salivary ducts in two cases.

In the present study, H. pylori oral colonization was seen in both the coccoid and the spiral forms. There are some other studies detecting H. pylori in the coccoid form. Many investigations have described whole bacterial cells, mainly of coccoid forms. The coccoid form of *H. pylori* is viable, but is not culturable and increases as infection proceeds. The coccoid form is more resistant to antibiotics and can spread to infect other cells in the absence of a therapeutic concentration of antibiotic.⁵⁶ Wang et al suggested that the coccoid form of H. pylori is viable and maintains the integrity of the nucleic acid contents and active protein synthesis.⁵⁷ In addition, the coccoid form of the microorganism is able to synthesize DNA.²² The present study detected the coccoid form of *H. pylori*, which might be proof for its longstanding persistence in the oral cavity and might reveal the role of *H. pylori* in the pathogenesis of the oral disorders examined. In this study, colonization and irregularly shaped bacteria and irregular dense bodies were found. Spiral, coccoid and degenerative forms and also irregularly shaped bacteria were found in other studies using electron microscopy.⁴² In the present study, in patients' files, there were no clinical reports for gastritis or other stomach disorders. Several studies support the hypothesis that the oral cavity is a reservoir for re-infection of the stomach. 21,58 On the other hand, some other investigations have shown that presence of H. pylori in the oral cavity does not relate to gastric infection and that H. *pylori* can also be found in the oral cavity without any gastric infection. ^{14,32,54,59} In a study carried out by Song et al, it was shown that H. pylori DNA sequences differed between oral samples and gastric samples within the same individual.⁶⁰

In conclusion, it is suggested that there is a relation between the presence of *H. pylori* in the oral cavity and in the oral lesions. It seems likely that the presence of *H. pylori* might be a risk factor for the developing oral lesions, ulcers and cancers. Oral infection sources such as dental plaque must be controlled to decrease the prevalence of oral cancer. The oral flora might be a diagnostic tool to predict oral lesions, such as oral cancer. Early detection and eradi-

cation of *H. pylori* in the oral cavity, especially in high-risk patients such as tobacco users, alcohol consumers, any patients with a history of gastritis or with cancer development in relatives, might prevent its consequences.

References

- Johnson NW, Jayasekara P, Amarasinghe AA. Squamous cell carcinoma and precursor lesions of the oral cavity: Epidemiology and etiology. *Periodontol* 2000 2011;57:19-37.
- Scully C. Oral squamous cell carcinoma; from an hypothesis about a virus, to concern about possible sexual transmission. *Oral Oncol* 2002;38:227-34.
- Lissowska J, Pilarska A, Pilarski P, Samolczyk-Wanyura D, Piekarczyk J, Bardin-Mikołłajczak A, et al. Smoking, alcohol, diet, dentition and sexual practices in the epidemiology of oral cancer in Poland. Eur J Cancer Prev 2003;12:25-33.
- Wallin KL, Wiklund F, Luostarinen T, Angström T, Anttila T, Bergman F, et al. A population-based prospective study of Chlamydia trachomatis infection and cervical carcinoma. *Int* J Cancer 2002;1:371-4.
- Nagy KN, Sonkodi I, Szöke I, Nagy E, Newman HN. The microflora associated with human oral carcinomas. *Oral On*col 1998;34:304-8.
- Mager DL, Haffajee AD, Devlin PM, Norris CM, Posner MR, Goodson JM. The salivary microbiota as a diagnostic indicator of oral cancer: A descriptive, non-randomized study of cancer-free and oral squamous cell carcinoma subjects. J Transl Med 2005;7:27-34.
- Mager DL, Haffajee AD, Socransky SS. Effects of periodontitis and smoking on the microbiota of oral mucous membranes and saliva in systemically healthy subjects. *J Clin Periodontol* 2003;30:1031-7.
- Marshall BJ, Warren JR. Unidentified curved bacilli in the stomach of patients with gastritis and peptic ulceration. *Lan*cet 1984;1:1311-5.
- Gebara EC, Pannuti C, Faria CM, Chehter L, Mayer MP, Lima LA. Prevalence of Helicobacter pylori detected by polymerase chain reaction in the oral cavity of periodontitis patients. *Oral Microbiol Immunol* 2004;19:277-80.
- Song Q, Haller B, Schmid RM, Adler G, Bode G. Helicobacter pylori in dental plaque: A comparison of different PCR primer sets. *Dig Dis Sci* 1999;44:479-84.
- Pytko-Polonczyk J, Konturek SJ, Karczewska E, Bielański W, Kaczmarczyk-Stachowska A. Oral cavity as permanent reservoir of Helicobacter pylori and potential source of reinfection. *J Physiol Pharmacol* 1996;47:121-9.
- Czesnikiewicz-Guzik M, Bielanski W, Guzik TJ, Loster B, Konturek SJ. Helicobacter pylori in the oral cavity and its implications for gastric infection, periodontal health, immunology and dyspepsia. J Physiol Pharmacol 2005;56:77-89.
- Butt AK, Khan AA, Khan AA, Izhar M, Alam A, Shah SW, Shafqat F. Correlation of Helicobacter pylori in dental plaque and gastric mucosa of dyspeptic patients. J Pak Med Assoc 2002;52:196-200.
- Chitsazi MT, Fattahi E, Farahani RM, FattahiS.Helicobacter pylori in the dental plaque: Is it of diagnostic value for gastric infection? *Med Oral Patol Oral Cir Bucal* 2006;11:E325-8.
- Silva DG, Stevens RH, Macedo JM, Albano RM, Falabella ME, Fischer RG, Veerman EC, Tinoco EM. Presence of Helicobacter pylori in supragingival dental plaque of individuals with periodontal disease and upper gastric diseases.

- Arch Oral Biol 2010;55:896-901.
- Mravak-Stipetić M, Gall-Troselj K, Lukac J, Kusić Z, Pavelić K, Pavelić J. Detection of Helicobacter pylori in various oral lesions by nested polymerase chain reaction (PCR). J Oral Pathol Med 1998:27:1-3.
- 17. Rubin JS, Benjamin E, Prior A, Lavy J. The prevalence of Helicobacter pylori infection in malignant and premalignant conditions of the head and neck. *J Laryngol Otol* 2003;117:118-21.
- Lehours P, Yilmaz O. Epidemiology of Helicobacter pylori infection. *Helicobacter* 2007;12 Suppl 1:1-3.
- Ernst PB, Gold BD. The disease spectrum of Helicobacter pylori: The immunopathogenesis of gastro-duodenal ulcer and gastric cancer. *Annu Rev Microbiol* 2000;54:615-40.
- Kuipers EJ. Review article: exploring the link between Helicobacter pylori and gastric cancer. *Aliment Pharmacol Ther* 1999;13 Suppl 1:3-11.
- Dowsett SA, Kowolik MJ. Oral Helicobacter pylori: Can we stomach it? Crit Rev Oral Biol Med 2003;14:226-33.
- Bode G, Mauch F, Malfertheiner P. The coccoid forms of Helicobacter pylori. Criteria for their viability. Epidemiol Infect 1993;111:483-90.
- Ishihara K, Miura T, Kimizuka R, Ebihara Y, Mizuno Y, Okuda K. Oral bacteria inhibit Helicobacter pylori growth. FEMS Microbiol Lett 1997;152:355-61.
- Okuda K, Ishihara K, Miura T, Katakura A, Noma H, Ebihara Y. Helicobacter pylori may have only a transient presence in the oral cavity and on the surface of oral cancer. *Microbiol Immunol* 2000;44:385-8.
- Madinier IM, Fosse TM, Monteil RA. Oral carriage of Helicobacter pylori: A review. *J Periodontol* 1997;68:2-6.
- Sugimoto M, Wu JY, Abudayyeh S, Hoffman J, Brahem H, Al-Khatib K, et al. Unreliability of results of PCR detection of Helicobacter pylori in clinical or environmental samples. J Clin Microbiol 2009;47:738-42.
- 27. Ge Z, Taylor DE. Helicobacter pylori--molecular genetics and diagnostic typing. *Br Med Bull* 1998;54:31-8.
- 28. Enroth H, Engstrand L. Immunomagnetic separation and PCR for detection of Helicobacter pylori in water and stool specimens. *J Clin Microbiol* 1995;33:2162-5.
- El-Zaatari FA, Nguyen AM, Genta RM, Klein PD, Graham DY. Determination of Helicobacter pylori status by reverse transcription-polymerase chain reaction. Comparison with urea breathe test. *Dig Dis Sci* 1995;40:109-13.
- Ito T, Kobayashi D, Uchida K, Takemura T, Nagaoka S, Kobayashi I, et al. Helicobacter pylori invades the gastric mucosa and translocates to the gastric lymph nodes. Lab Invest 2008;88:664-81.
- Gao J, Li Y, Wang Q, Qi C, Zhu S. Correlation between distribution of Helicobacter pylori in oral cavity and chronic stomach conditions. *J Huazhong Univ Sci Technolog Med Sci* 2011;31:409-12.
- Song Q, Lange T, Spahr A, Adler G, Bode G. Characteristic distribution pattern of Helicobacter pylori in dental plaque and saliva detected with nested PCR. J Med Microbiol 2000;49:349-53.
- Amieva MR, Vogelmann R, Covacci A, Tompkins LS, Nelson WJ, Falkow S. Disruption of the epithelial apical-junctional complex by Helicobacter pylori Cag A. Science 2003;300:1430-4.
- Naumann M, Crabtree JE. Helicobacter pylori-induced epithelial cell signalling in gastric carcinogenesis. *Trends Microbiol* 2004;12:29-36.
- 35. Peek RM Jr. IV. Helicobacter pylori strain-specific activation of signal transduction cascades related to gastric in-

- flammation. Am J Physiol Gastrointest Liver Physiol 2001;280:G525-30.
- 36. Baik SC, Youn HS, Chung MH, Lee WK, Cho MJ, Ko GH, et al. Increased oxidative DNA damage in Helicobacter pylori-infected human gastric mucosa. *Cancer Res* 1996;56:1279-82.
- Han BG, Kim HS, Rhee KH, Han HS, Chung MH. Effects of rebamipide on gastric cell damage by Helicobacter pyloristimulated human neutrophils. *Pharmacol Res* 1995;32:201-7.
- 38. Youn HS, Ko GH, Chung MH, Lee WK, Cho MJ, Rhee KH. Pathogenesis and prevention of stomach cancer. *J Korean Med Sci* 1996;11:373-85.
- Perez-Perez GI, Dworkin BM, Chodos JE, Blaser MJ. Campylobacter pylori antibodies in humans. *Ann Intern Med* 1988;109:11-7.
- Negrini R, Savio A, Appelmelk BJ. Autoantibodies to gastric mucosa in Helicobacter pylori infection. *Helicobacter* 1997;2Suppl 1:S13-6.
- Sudhakar U, Anusuya CN, Ramakrishnan T, Vijayalakshmi R. Isolation of Helicobacter pylori from dental plaque: A microbiological study. *J Indian Soc Periodontol* 2008;12:67-72.
- 42. Necchi V, Candusso ME, Tava F, Luinetti O, Ventura U, Fiocca R, *et al.* Intracellular, intercellular, and stromal invasion of gastric mucosa, preneoplastic lesions, and cancer by Helicobacter pylori. *Gastroenterology* 2007;132:1009-23.
- Ndawula EM, Owen RJ, Mihr G, Borman P, Hurtado A. Helicobacter pylori bacteraemia. Eur J Clin Microbiol Infect Dis 1994;13:621.
- Bode G, Malfertheiner P, Ditschuneit H. Pathogenetic implications of ultrastructural findings in Campylobacter pylori related gastroduodenal disease. *Scand J Gastroenterol Suppl* 1988:142:25-39.
- Bode G, Malfertheiner P, Ditschuneit H. Invasion of campylobacter-like organisms in the duodenal mucosa in patients with active duodenal ulcer. *Klin Wochenschr* 1987;65:144-6.
- Petersen AM, Krogfelt KA. Helicobacter pylori: An invading microorganism? A review. FEMS Immunol Med Microbiol 2003;36:117-26.
- Leimola-Virtanen R, Happonen RP, Syrjänen S. Cytomegalovirus (CMV) and Helicobacter pylori (HP) found in oral mucosal ulcers. *J Oral Pathol Med* 1995;24:14-7.
- Cirak MY, Ozdek A, Yilmaz D, Bayiz U, Samim E, Turet S. Detection of Helicobacter pylori and its Cag A gene in tonsil and adenoid tissues by PCR. Arch Otolaryngol Head Neck Surg 2003;129:1225-9.
- Birek C, Grandhi R, McNeill K, Singer D, Ficarra G, Bowden G. Detection of Helicobacter pylori in oral aphthous ulcers. *J Oral Pathol Med* 1999;28:197-203.
- Fritscher AM, Cherubini K, Chies J, Dias AC. Association between Helicobacter pylori and recurrent aphthous stomatitis in children and adolescents. *J Oral Pathol Med* 2004;33:129-32.
- Braakhuis BJ, Tabor MP, Leemans CR, van der Waal I, Snow GB, Brakenhoff RH. Second primary tumors and field cancerization in oral and oropharyngeal cancer: Molecular techniques provide new insights and definitions. *Head Neck* 2002;24:198-206.
- 52. Rennemo E, Zatterstrom U, Boysen M. Impact of second primary tumors on survival in head and neck cancer: An analysis of 2,063 cases. *Laryngoscope* 2008;118:1350-6.
- Marshall JR, Graham S, Haughey BP, Shedd D, O'Shea R, Brasure J, et al. Smoking, alcohol, dentition and diet in the epidemiology of oral cancer. Eur J Cancer B Oral Oncol

- 1992;28B:9-15.
- Czesnikiewicz-Guzik M, Loster B, Bielanski W, Guzik TJ, Konturek PC, Zapala J, et al. Implications of oral Helicobacter pylori for the outcome of its gastric eradication therapy. *J ClinGastroenterol* 2007;41:145-51.
- Ko GH, Kang SM, Kim YK, Lee JH, Park CK, Youn HS, et al. Invasiveness of Helicobacter pylori into human gastric mucosa. *Helicobacter* 1999;4:77-81.
- Chu YT, Wang YH, Wu JJ, Lei HY. Invasion and multiplication of Helicobacter pylori in gastric epithelial cells and implications for antibiotic resistance. *Infect Immun* 2010;78:4157-65.
- 57. Wang XF, Wang KX. Cloning and expression of vac A gene fragment of Helicobacter pylori with coccoid form. *J Chin*

- Med Assoc 2004;67:549-56.
- 58. Oshowo A, Gillam D, Botha A, Tunio M, Holton J, Boulos P, et al. Helicobacter pylori: The mouth, stomach, and gut axis. *Ann Periodontol* 1998;3:276-80.
- Teoman I, Ozmeriç N, Ozcan G, Alaaddinoğlu E, Dumlu S, Akyön Y, et al. Comparison of different methods to detect Helicobacter pylori in the dental plaque of dyspeptic patients. Clin Oral Investig 2007;11:201-5.
- Song Q, Spahr A, Schmid RM, Adler G, Bode G. Helicobacter pylori in the oral cavity: High prevalence and great DNA diversity. *Dig Dis Sci* 2000;45:2162-7.