## **Dental Research, Dental Clinics, Dental Prospects**

# **Case Report**

# **Bi-rooted Primary Maxillary Canines: A Case Report**

Maryam Talebi <sup>1</sup>• Iman Parisay<sup>2</sup>\* • Fatemeh Khorakian<sup>3</sup> • Mohammad Bagherian<sup>4</sup>

Received: 20 February 2010; Accepted: 1 September 2010 J Dent Res Dent Clin Dent Prospect 2010; 4(3):101-103 This article is available from: http://dentistry.tbzmed.ac.ir/joddd

© 2010 The Authors; Tabriz University of Medical Sciences

This is an Open Access article distributed under the terms of the Creative Commons Attribution License (http://creativecommons.org/licenses/by/3.0), which permits unrestricted use, distribution, and reproduction in any medium, provided the original work is properly cited.

#### Abstract

This report presents a rare case of bi-rooted primary maxillary canines. A 6-year-old girl presented at the Department of Pediatric Dentistry, Faculty of Dentistry, Mashhad University of Medical Sciences, Iran, with the chief complaint of pain in the lower right quadrant of her dentition. Radiographic examination revealed bifurcation of primary maxillary canine roots. This report discusses the possible etiology of bi-rooted canines, implications for the developing dentition, and treatment options for these teeth.

Key words: Bi-rooted canines, morphology, primary teeth.

#### Introduction

Rewer abnormalities of size and morphology occur in the primary dentition compared to permanent teeth. The primary maxillary canine normally possesses a single conical root. Bi-rooted primary canines are very rare; only a few cases have been reported in Japanese, African-American, Caucasian and Pueblo Indian children. The dental literature contains many articles reporting anomalies of the permanent dentition. There are especially fewer primary radicular anomalies compared to permanent radicular anomalies.

This report describes a case of bi-rooted primary maxillary canines in an Iranian girl, in which the bifurcations extended mesially and distally to increase the awareness of morphological aberrations of this situation.

# Case Report

A 6-year-old girl was brought to the Department of

Pediatric Dentistry, Faculty of Dentistry, Mashhad University of Medical Sciences, Mashhad, Iran, with the chief complaint of lower right molar pain. The patient's medical history did not reveal any systemic abnormality or congenital disease. Intra-oral examination revealed a fully erupted, early mixed dentition with multiple deep carious lesions in several primary teeth. Oral hygiene instruction and dietary recommendations were first provided in an attempt to counteract the patient's poor oral hygiene and high incidence of caries. Clinical and radiographic examinations indicated that the primary right mandibular first molar and left maxillary first molar needed to be extracted, and that root canal therapy and restorations were necessary for many teeth (including the maxillary canines). Periapical and panoramic radiographs did not clearly show that maxillary canines were double-rooted, with clinical examination showing normal canine shape and size (Figures 1 and 2). However, radiographic images revealed mesiodistally expanded pulp chambers and bifurcated roots

<sup>&</sup>lt;sup>1</sup>Associate Professor, Faculty of Dentistry, Department of Pediatric Dentistry, Mashhad University of Medical Sciences, Mashhad, Iran

Assistant Professor, Faculty of Dentistry, Department of Pediatric Dentistry, Shahid Sadooghi University of Medical Sciences, Yazd, Iran

<sup>&</sup>lt;sup>3</sup>Post-graduate Student, Faculty of Dentistry, Department of Pediatric Dentistry, Mashhad University of Medical Sciences, Mashhad, Iran

<sup>&</sup>lt;sup>4</sup>Dentist, Private Practice, Mashhad, Iran

<sup>\*</sup>Corresponding Author; E-mail: parisayi@mums.ac.ir

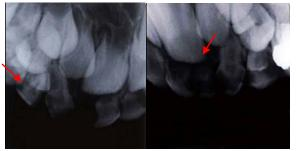

Figure 1. Periapical radiographic view of the double-rooted maxillary primary canines.

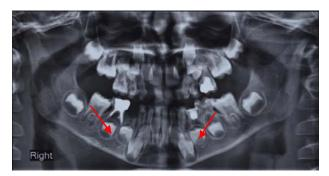

Figure 2. Panoramic view of the patient.

(Figures 1 & 2). The bifurcation was located at the lower third of the roots, with mesiodistal apical divergence. This divergence was particularly pro-

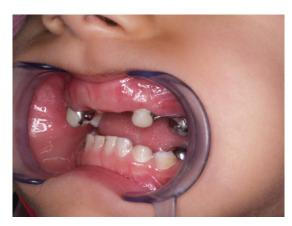

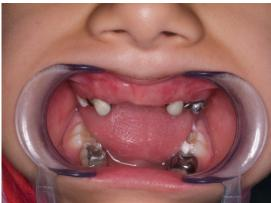

Figure 3. Intra-oral photographs of the patient.

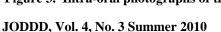

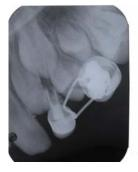

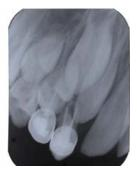

Figure 4. Periapical radiographs after treatment of canines.

nounced in the maxillary left canine.

Parental consent was obtained to proceed with the treatment approach. Both maxillary canines exhibited deep inter-proximal carious lesions with pulp chamber involvement. These lesions were treated with pulpectomy and stainless steel crowns (Figures 3 & 4).

The mandibular canines were found to be single-rooted.

## Discussion

Previously reported cases of bi-rooted primary canines are summarized in Table 1. A literature review revealed a high tendency for this anomaly to occur bilaterally in males in the maxilla (Table 1). The case reported here affected an Iranian female, and the anomaly was bi-lateral in the maxilla.

The etiology of supernumerary roots in the human dentition is poorly understood. Kelly (1978) suggested that bifurcated roots may be related to the medial growth of Hertwig's epithelial root sheath (HERS).8 Formed by the enamel organ, HERS moulds the shape of roots and initiates dentin formation. The sheath develops differently in single- and multi-rooted teeth.<sup>4</sup> In the early stages of root formation, a defect in the dental lamina may contribute to the development of bi-rooted canines. Other researchers have suggested that fusion or germination may be related to the clinical presentation of supernumerary roots.<sup>7-11</sup> Abnormalities in the morphodifferentiation of canines may also be etiological factors. Such abnormalities may be genetically determined or be associated with environmentally induced cellular changes.2 For normal exfoliation to occur, the permanent successor must resorb the roots evenly. The anomaly of the permanent canine or eruption of the permanent canine may not lead to normal exfoliation of the primary canine. This unusual root anomaly can lead to endodontic and extraction complications, as well as problems in permanent tooth eruption. It should be kept in mind during endodontic therapy that the number of root canals may exceed the number of roots. Observation of bi-rooted primary canines during growth and development may prevent subsequent problems.

#### Conclusion

While bi-rooted primary canines cannot be detected by routine intra-oral examination, they are radiographically apparent. This unusual root anatomy can lead to endodontic and extraction complications. Observation of bi-rooted primary canines during growth and development may prevent subsequent problems.

### References

- Nelson SJ, Ash JR. Wheeler's Dental anatomy, physiology and occlusion, 9th ed. St. Louis: Saunders Elsevier; 2010: 48-67
- Muchizuki K, Ohtawa Y, Kubo S, Machida Y, Yakushiji M. Bifurcation, birooted primary canines: A case report. *Int J Paediatr Dent* 2001; 11:380-85.

- 3. Atac AS, Cetinguc A. Primary maxillary bi-lateral birooted canines: Report of two cases. *Hacettepe Dishekimligi Fakultesi Dergisi* 2005;29:24-28.
- Orhan AI, Sari S. Double-rooted primary canines: A report of three cases. J Indian Soc Pedod Prev Dent 2006;24:204-8.
- Dhanpal PK, King NM. Bi-lateral maxillary bi-rooted primary canines: report of case. *J Clin Pediater Dent* 2009; 34:113-6.
- 6. Ott NV, Ball RN. Birooted primary canines: Report of three cases. *Paediatr Dent* 1996; 18: 328-30.
- Winkler MP, Ahmad R. Multirooted anomalies in the primary dentition of Native Americans. *J Am Dent Assoc* 1997; 128: 1009-11.
- 8. Kelly JR. Birooted primary canines. *Oral Surg Oral Med Oral Pathol* 1978; 46: 872.
- 9. Ishikawa G, Akiyoshi M. *Oral Pathology*, 3rd ed. Kyoto: Nagasue; 1986: 1-26. [in Japanese]
- Regezi JA, Sciubba JJ, Jordan RCK. Abnormalities of teeth.
  In: Oral Pathology: Clinical Pathologic Correlations, 5th ed. St. Louis: Saunders Elsevier; 2007: 494-520.
- Neville BW, Damm DD, White DK. Developmental disturbances of oral and maxillofacial region. In: *Color Atlas of Clinical Oral Pathology*, 2nd ed. St. Louis: BC Decker; 1999: 62-65.